# Clinical Image

# Gastric Schwannoma with Regional Lymphadenopathy Diagnosed by Endoscopic Ultrasonography-Guided Biopsy

Kim SK<sup>1</sup>, Fujii Y<sup>1</sup>, Fujii T<sup>1</sup>, Yuasa K<sup>1</sup>, Takami M<sup>1</sup>, Okuda T<sup>1</sup>, Hayakumo T<sup>1</sup>, Kobayashi H<sup>2</sup>, Koma Y<sup>3</sup> and Kim SR<sup>1\*</sup>

<sup>1</sup>Department of Gastroenterology, Kobe Asahi Hospital, Kobe, Japan

<sup>3</sup>Division of Pathology, Department of Pathology, Kobe University Graduate School of Medicine, Kobe, Japan

Received: 11 June 2020 Accepted: 21 June 2020 Published: 23 June 2020

### \*Corresponding author:

Soo Ryang Kim, Department of Gastroenterology, Kobe Asahi Hospital 3-5-25 Bouou-jicho, Nagata-ku, Kobe, 653-0801, Japan, Tel: +81-78-612-5151; Fax: +81-78-612-5152, E-mail: asahi-hp@arion.ocn.ne.jp

# 1. Clinical Image

A 71-year-old man, referred to our hospital, presented with a 5×5 cm gastric submucosal tumor with central ulceration at the greater curvature of the lower body as disclosed by upper gastrointestinal endoscopy and endoscopic ultrasonography (EUS). A contrast-enhanced computed tomography scan of the abdomen revealed a 5×5 cm mass in the stomach and enlargement of regional lymph nodes (Figure 1A, B, C, D). EUS guided biopsy was carried out. Histopathological examination revealed spindle-shaped cells arranged in a trabecular pattern, and infiltration of crushed lymphoid cells (Figure 2A, B). The biopsy specimen was positive for S-100 protein, but negative for SMA, c-kit, and CD34 (Figure 2C). The tumor was diagnosed as gastric schwannoma. Considering the possibility of malignancy attribute to old age and regional lymph node enlargement, a partial laparoscopic gastrectomy and dissection of regional lymph nodes was carried out. The submucosal tumor measuring 50×50×35 mm was resected (Figure 2D). The absence of tumor cells in the resected regional lymph nodes indicated reactive lymphadenopathy. The patient has shown no recurrence at two-month follow-up.

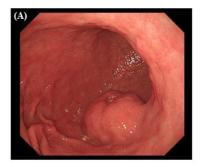

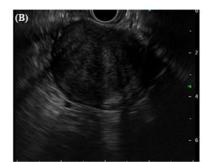

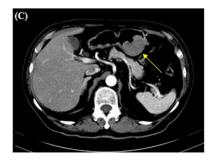

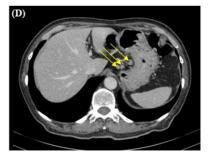

Figures 1: A. Upper gastrointestinal endoscopy showing a submucosal 5×5 cm elevated tumor with ulceration at the greater curvature of the lower body of the stomach.

& Author Contributions: Kim SK, Fujii Y, These authors contributed equally to this work.

©2020 Kim SR. This is an open access article distributed under the terms of the Creative Commons Attribution License, which permits unrestricted use, distribution, and build upon your work non-commercially

<sup>&</sup>lt;sup>2</sup>Department of Radiology, Kobe Asahi Hospital, Kobe, Japan

B. Endoscopic ultrasonography image showing a well defined heterogeneously hypoechoic mass with marginal halos, but without internal echogenic foci arising from the proper muscle layer of the stomach.

C. CT image showing a protruded lesion in the stomach.

D. CT image showing enlarged regional lymph nodes.

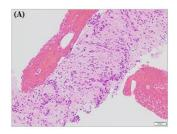

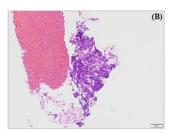

(Figure 2A, B): A. HE staining showing spindle-shaped cells arranged in a trabecular pattern.

B. HE staining showing infiltration of crushed lymphoid cells.



Figure 2C: Immunohistochemical staining showing positivity for S-100 protein.

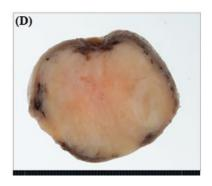

Figure 2D: Resected tumor measuring  $5\times5\times3.5$  cm with the cut surface showing a firm yellowish white tumor.

Schwannoma is rare in the stomach, occurring with a frequency similar to that of leiomyoma. These tumors often occur in older adults, and form intramural masses of 2-10 cm that can ulcerate and present in a manner similar to GIST, gross features included. But they can be distinguished from GISTs since they are negative for KIT and DOG1, and usually also for CD34 [1].

Several studies have described EUS characteristics of gastric schwannoma [2, 3]: it is a round homogenous mass that usually localizes in muscularis propria, with marginal halos, but without internal echogenic foci [4]: it sometimes exhibits heterogeneously hypoechoic lesions with lower echogenicity compared with the surrounding normal proper muscle layer [5].

EUS guided biopsy was effective in diagnosing gastric schwannoma in the present case.

#### 2. Acknowledgments

The authors thank Dr Madoka Takao for scientific advice and Ms. Mika Matsui for excellent technical assistance.

#### References

- Miettinen M, Fletcher CDM, Kindblom LG, Tsui WMS: Mesenchymal tumours of the stomach: in Bosman FT, Carneiro F, Hruban RH,
  Theise ND (eds): WHO Classification of Tumours of the Digestive
  System, ed 4. Lyon, IARC. 2010; 74-9.
- 2 Rana SS, Sharma V, Sharma R, Gunjan D, Dhalaria L, Gupta R et al. Gastric gastrointestinal stromal tumor mimicking cystic tumor of the pancreas: diagnosed by endoscopic ultrasound-fine-needle aspiration. Endosc Ultrasound. 2015; 4: 351-2.
- Yegin EG, Duman DG. Small EUS-suspected gastrointestinal stromal tumors of the stomach: an overview for the current state of management. Endosc Ultrasound. 2016; 5: 69-77.
- Jung MK, Jeon SW, Cho CM, Tak WY, Kweon YO, Kim SK et al. Gastric schwannomas: endosonographic characteristics. Abdom Imag. 2008; 33: 388-90.
- Yoon JM, Kim GH, Park DY, Shin NR, Ahn S, Park CH et al. Endosonographic features of Gastricschwannoma: a single center experience. Clin Endosc. 2016; 49: 548-54.