Japanese Journal of Gastroenterology and Hepatology

Case Report ISSN 2435-1210 | Volume 7

Malignant Tracheo-Esophageal Fistula: Case Report

Choi J*

Department of Radiation Oncology, Kosin University Gospel Hospital, Busan, Korea

*Corresponding author:

Jihoon Choi,

Department of Radiation Oncology, Kosin University Gospel Hospital, Busan, Korea. 262, Gamcheon-ro, Seo-gu, Busan, Korea, E-mail: 1stdr@naver.com Received: 11 Oct 2021 Copy

Accepted: 22 Oct 2021 Published: 26 Oct 2021

J Short Name: JJGH

Copyright:

©2021 Choi J, This is an open access article distributed under the terms of the Creative Commons Attribution License, which permits unrestricted use, distribution, and build upon your work non-commercially.

Keywords:

Esophagogastroduodenoscopy (EGD); CRT; tracheo-esophageal fistula (TEF)

Citation:

Choi J, Malignant Tracheo-Esophageal Fistula: Case Report. Japanese J Gstro Hepato. 2021; V7(8): 1-5

1. Abstract

A 64-year-old male patient diagnosed with locally advanced esophageal cancer complicated by tracheo-esophageal fistula. Esophagogastroduodenoscopy (EGD), contrasted CT and PET-CT showed mid esophageal lesion. Bronchial fibroscopy (BFS) revealed protruding nodular mass invasion from esophagus at the distal trachea and fistula. An esophageal endoprosthesis was used for tracheoesophageal fistula of malignant origin. He received definitive chemoradiotherapy. Follow up contrasted CT showed partial response at primary site. And bronchial fibroscopy (BFS) showed regressed tumor with fibrotic change of fistula.

2. Introduction

Currently, CRT is one of the alternatives for unresectable T4 esophageal cancer although evidence-based data on CRT as a treatment strategy is limited and the treatment response remains uncertain [1]. A severe complication of advanced esophageal carcinoma is esophageal fistula, and most probably chemoradiotherapy that affect the walls of the esophagus and adjacent organs increase the susceptibility of fistula formation [2]. Malignant tracheo-esophageal fistula (TEF) is a serious complication of cancer arising usually in the esophagus, lung, or tracheobronchial tree. Repeated aspiration and pneumonia

lead to rapid deterioration and death [3]. Treatment of TEF includes such as Surgical bypass of the lesion, enterostomies, esophageal endoprostheses, and supportive care [4-6].

We conclude that insertion of an esophageal endoprosthesis should be the usual preferred option for palliative treatment of malignant TEF.

3. Case Report

We report the case of a 64-year-old male patient diagnosed with locally advanced squamous cell carcinoma of esophageal cancer complicated by tracheo-esophageal fistula. The patient had symptom of dysphagia. Esophagogastroduodenoscopy (EGD) showed a circumferential mass forming stricture at mid esophagus (Figure 1). Contrasted CT and PET MIP showed hypermetabolic mid esophageal lesion (Figure 2A and Figure 2B). Bronchial fibroscopy (BFS) revealed protruding nodular mass invasion from esophagus at the distal trachea and fistula (Figure 3). The patient was hospitalized. An esophageal endoprosthesis was used for tracheoesophageal fistula of malignant origin (Figure 4). He received definitive chemoradiotherapy. At 6 months, contrasted CT showed partial response at primary site (Figure 5). At 6 months, BFS showed regressed tumor with fibrotic change of fistula (Figure 6).

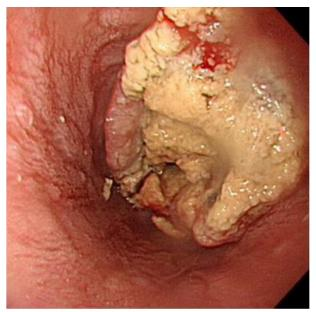

Figure 1. Esophagogastroduodenoscopy (EGD) showed a circumferential mass forming stricture at mid esophagus.

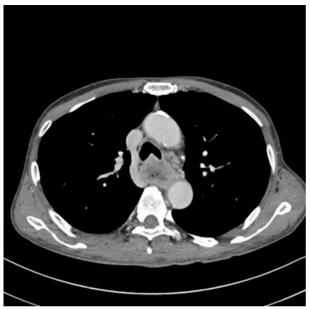

Figure 2A. Contrasted CT showed mid esophageal lesion.

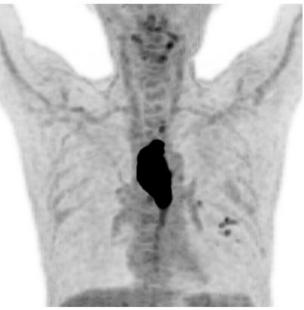

 $\textbf{Figure 2B}. \ \text{PET MIP showed hypermetabolic mid esophageal lesion without metastasis}.$

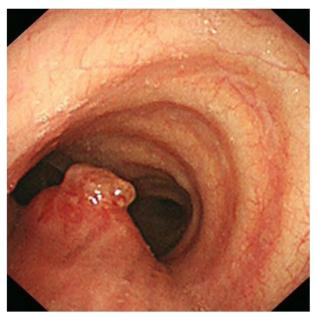

Figure 3:. Bronchial fibroscopy (BFS) revealed protruding nodular mass invasion from esophagus at the distal trachea and fistula.

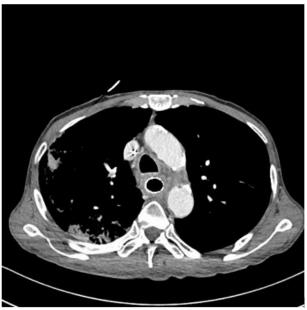

Figure 4. CT of an esophageal endoprosthesis for tracheoesophageal fistula of malignant origin.

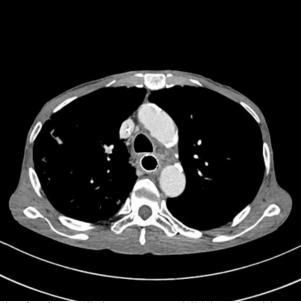

Figure 5. At 6 months after chemoradiotherapy contrasted CT showed partial response at primary site.

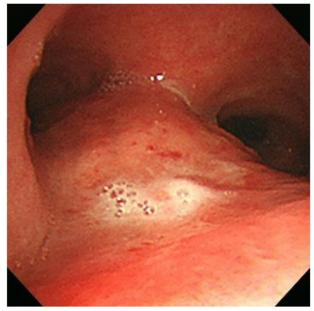

Figure 6. At 6 months after chemoradiotherapy BFS showed regressed tumor with fibrotic change of fistula.

4. Discussion

Esophageal cancer is one of the leading causes of cancer-related mortality worldwide with a high prevalence in Asia [7,8]. chemoradiotherapy (CRT) is the standard of care for the treatment of locally advanced esophageal cancer [1, 9, 10]. According to the 7th edition of the American Joint Committee on Cancer (AJCC) staging manual, esophageal carcinoma invading the aorta, vertebral body, or trachea is classified as T4b disease [11]. T4b Esophageal cancer is usually ineligible for initial surgery [12]. Currently, Chemoradiotherapy (CRT) is one of the alternatives for unresectable T4 esophageal cancer although evidence-based data on CRT as a treatment strategy is limited and the treatment response remains uncertain [1]. A severe complication of advanced esophageal carcinoma is esophageal fistula, and most probably chemoradiotherapy that affect the walls of the esophagus increase the susceptibility of fistula formation [2]. And fistula formation may be aggravated due to CRT-induced tumor necrosis that results in rapid tumor regression in the absence of regeneration of normal esophageal tissue [13, 14]. Malignant tracheo-esophageal fistula (TEF) is a serious complication of cancer arising usually in the esophagus, lung, or tracheobronchial tree. Repeated aspiration and pneumonia lead to rapid deterioration and death [3, 15]. Treatment of TEF includes such as Surgical bypass of the lesion, enterostomies, esophageal endoprostheses, and supportive care [4-6].

Our patient diagnosed with locally advanced esophageal cancer complicated by tracheo-esophageal fistula at diagnosis. An esophageal endoprosthesis was used for tracheoesophageal fistula of malignant origin (Figure 4). The patient received definitive chemoradiotherapy without severe toxicities. At 6 months, contrasted CT showed partial response at primary site (Figure 5). At 6 months, BFS showed regressed tumor with fibrotic change of fistula (Figure 6). Insertion of an esophageal endoprosthesis could be the usual preferred option for palliative treatment of malignant tracheo-esophageal fistula (TEF) before chemoradiotherapy.

References

- Ajani JA, D'Amico TA, Bentrem DJ, Chao J, Corvera C, Das P et al. Esophageal and esophagogastric junction cancers, Version 2.2019, NCCN clinical practice guidelines in oncology. J Natl Compr Canc Netw 2019; 17: 855-83.
- Kawakami T, Tsushima T, Omae K, Ogawa H, Shirasu H, Kito Y et al. Risk factors for esophageal fistula in thoracic esophageal squamous cell carcinoma invading adjacent organs treated with definitive chemoradiotherapy: a monocentric case-control study. BMC Cancer 2018; 18.
- Reed MF, Mathisen DJ. Tracheoesophageal fistula. Chest Surg Clin N Am. 2003; 13: 271-89.
- Burt M. Management of malignant esophagorespiratory fistula. Chest Surg Clin N Am. 1996; 6: 765-76.
- Dimofte G, Crumpei F, Grigoraş M, Isloi A, Grigoraş I. Rom Stenting for cervical tracheo-esophageal malignant fistula: a case report. J Gastroenterol. 2002; 11: 153-8.
- Baltayiannis N, Magoulas D, Bolanos N, Anagnostopoulos D, Kaya A, Kontogiannopoulos Ch et al. Expandable wall stents for treatment of tracheoesophageal fistulas of malignant origin. J BUON. 2006; 11: 457-62.
- Liang H, Fan JH, Qiao YL. Epidemiology, etiology, and prevention of esophageal squamous cell carcinoma in China. Cancer Biol Med. 2017; 14: 33-41.
- 8. Siegel RL, Miller KD, Jemal A. Cancer statistics. 2019. CA Cancer J Clin. 2019; 69: 7-34.
- M al-Sarraf M, Martz K, Herskovic A, Leichman L, Brindle JS, Vaitkevicius VK et al. Progress report of combined chemoradiotherapy versus radiotherapy alone in patients with esophageal cancer: an intergroup study. J Clin Oncol. 1997; 15: 277-84.
- van Hagen P, Hulshof MC, van Lanschot JJ, Steyerberg EW, van Berge Henegouwen MI, Wijnhoven BP et al. Preoperative chemoradiotherapy for esophageal or junctional cancer. N Engl J Med. 2012; 366: 2074-84.

- Rice TW, Blackstone EH, Rusch VW. 7th edition of the AJCC Cancer Staging Manual: esophagus and esophagogastric junction. Ann Surg Oncol. 2010; 17: 1721-4.
- Miyata H, Sugimura K, Motoori M, Omori T, Yamamoto K, Yanagimoto Y et al. Clinical implications of conversion surgery after induction therapy for T4b thoracic esophageal squamous cell carcinoma. Ann Surg Oncol. 2019; 26: 4737-43.
- Hirano H, Boku N. The current status of multimodality treatment for unresectable locally advanced esophageal squamous cell carcinoma. Asia Pac J Clin Oncol. 2018; 14: 291-9.
- 14. Wang H, Ke M, Li W, Wang Z, Li H, Cong M et al. Chinese expert consensus on diagnosis and management of acquired respiratory-digestive tract fistulas. Thorac Cancer. 2018; 9: 1544-55.
- Hause DW, Kagan AR, Fleischman E, Harvey JC. Tracheo-esophageal fistula complicating carcinoma of the esophagus. Am Surg. 1992; 58: 441-2.