Japanese Journal of Gastroenterology and Hepatology

Mini Review

ISSN: 2435-1210 | Volume 8

Impact of Plasmodium Falciparum Malaria on Liver and Red Blood Cell

Rangel G^{1*} Leksomboon $R^{2,3*}$ and Wanram S

¹Department of Exacts and Natural Sciences, National Institute of Science and Technology, Timor-Leste

²College of Medicine and Public Health, Ubon Ratchathani 34190, Thailand

³Center for Excellence in Biomedical Sciences and Engineering, Ubon, Ratchathani 34190, Thailand

*Corresponding author:

Gregorio Rangel, Department of Exacts and Natural Sciences, National Institute of Science and Technology, Timor-Leste, Thailand, E-mail: gregoriorangel20@gmail.com Ratana Leksomboon, College of Medicine and Public Health, Ubon Ratchathani 34190, Thailand, E-mail: ratana_tlek@yahoo.com Received: 12 Feb 2022 Accepted: 21 Feb 2022 Published: 28 Feb 2022 J Short Name: JJGH

Copyright:

©2022 Rangel G, Leksomboon R, This is an open access article distributed under the terms of the Creative Commons Attribution License, which permits unrestricted use, distribution, and build upon your work non-commercially.

Citation:

Rangel G, Impact of Plasmodium Falciparum Malaria on Liver and Red Blood Cell. Japanese J Gstro Hepato. 2022; V8(8): 1-5

Keywords:

Tropical diseases; Parasitology; Malaria; P. falciparum, Red blood cells; Liver and pathophysiology

1. Abstract

Malaria remains one of the greatest public health challenges worldwide, particularly in tropical and sub-tropical countries. Estimates about 212 million and 429.000 death per year worldwide. The liver and Red Blood Cell (RBC) are the organ that has clearly changed in the early stages of infection. The aim of this study was to elucidate the inflamed sinusoidal area showing the change of liver morphology in severe *Plasmodium falciparum (P. falciparum)* malaria infection and red blood cell anatomical changes. *P. falciparum* malaria invasion associated with endothelial activation and expression of adhesion molecules. Some infected RBCs can be eliminated by the host immune system. However, some carry on infection which leading to severe malaria. Decrease deformability of erythrocyte infected by malaria parasites may play a role of enrichment in the liver. The different sizes and shapes of infected RBC in the liver were resulted diversity morphological of RBCs and their function in the infected organs.

2. Introduction

Malaria transmitted by an infected female *Anopheles* mosquito, to vertebrata host. Five plasmodium malaria species are consisting of *P. ovale, P. malariae, P. knowlesi, P. vivax and P. falciparum* [1]. However, *P. vivax and P. falciparum* have mostly caused malaria diseases worldwide, nowadays. Most of the cases in 2016 were in the African region (90%), followed by South-East Asia region (7%) and Eastern Mediterranean region (2%) [2]. In Thailand, the incidence rate continues decrease from the average number of cases per 1.000 population was 0.55, 0.48, and 0.24 in 2013, 2014 and 2015, respectively [3].

P. falciparum malaria infection may consequence acute illness such as hepatorenal syndrome, fulminant hepatic failure, acute hepatitis, i.e. jaundice, encephalopathy, pulmonary oedema, anemia, septicemia, hypoglycemia, acidosis, abdominal pain with diarrhea, hepatosplenomegaly, renal failure spontaneous bleeding coagulopathy, hyper-pyrexia, and unarousable coma [4].

During *P. falciparum* infection, infected RBC (iRBC) adheres to the endothelial microvasculature of several organs, due to expression of a protein named *P. falciparum* erythrocyte membrane protein 1 (PfEMP1) binds to extracellular adhesion molecule 1 (ICAM-1) and mediated cytoadherence [5]. Parasite sequestration correlated with parasitemia level and disease severity. In the lung tissue, the exudative phase is the starting point of the syndrome, where damage to the endothelial barrier occurs, due to necrosis, resulting in edema that spills out into alveoli, causing the formation of a hyaline membrane in the alveolar wall [6].

From any infected organ's tissues, the motile sporozoite may enter the blood vessels. Accordingly, in the hepatic sinusoid, they penetrate through Kupffer cells into space of Disse and invade hepatocyte [7]. This process may produce Program Cell Death (PCD) which mediated by various stimuli, including hormones, cytokines, growth factors, bacterial or viral infection as well as immune response. It can occur in the liver and other human organs if left treated [8].

3. Plasmodium Falciparum Malaria Infection

This review provides an overview of the most important scientific literature on malaria infection, which leading to pathophysiology and clinical features in the liver and Red Blood Cells (RBC). Some reviews have been published related with liver involvement in P. falciparum malaria and histo-pathological analysis, liver hepatopathy and evaluation of liver function in P. falciparum malaria. The aim of this study is to show the process and mechanism of malaria infection which caused severe malaria in the liver stage and RBCs anatomical changes. The highlight as a knowledge gap of improper function of the infected liver and RBCs as well. An infected female *Anopheles* mosquito bites human and transfer motile sporozoite stages into the skin. The sporozoites invade liver then form the schizont. Sporozoites produce more merosomes in the liver stage which called exo-eryhtrocyte [9]. After passing through kuffer cells, sporozoites inhibit hepatocyte cell death until merosome mature. The parasites than induce cell death and merozoites are released into blood stream to invade erythrocyte and initiate the asexual blood stage of the life cycle of the plasmodium as indicate in the (Figure 1) *P. falciparum* malaria life cycle.

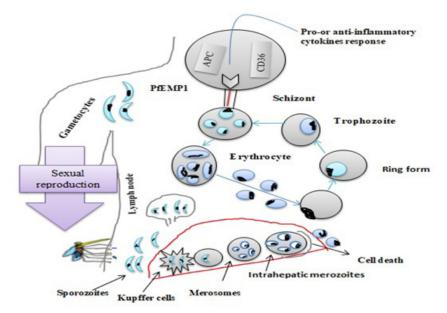

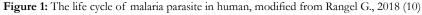

In the life cycle, plasmodium parasites are transmitted to human host through bite from an infected Anopheles mosquito. Sporozoites enter lymph node while sporozoites remain in the dermis. Sporozoites in lymph vessel stop at the proximal lymph node especially superficial vessel and some partially differentiate into exo-eryhrocytic stages. After passing kupffer cells and sporozoites inhibit cell death until merosomes mature, finally. Schizonts rupture and released merozoites into bloodstream to invade erythrocytes than start the asexual blood stage of the life cycle of the plasmodium. Merozoites released and invade Red Blood Cells (RBC). On one hand, parasites continue develop itself from one stage to another stages such as immature trophozoites stage, mature trophozoites stage, schizont stage, and gametocytes stage. On the other hand, PfEMP-1 expression recognized by host receptor such as Cluster Differential 36 (CD36). Thus, PfEMP1 mediated adhere of iRBCs to human endothelial receptors are associated with the most severe form of the disease such as cerebral and pregnancy associated malaria.

4. Anatomical Changes of Liver in Severe Malaria Infection

The liver is organized from many lobules, which constitute its functional units. Each lobule is composed of a Central Vein (CV), from which hepatocyte cords radiate towards portal triads. The portal triad consists of a portal vein, hepatic artery and biliary duct. Hepatocyte cords are single-cell sheets of hepatocytes separated by sinusoids that carry blood from the portal triads to the central vein (Figure 2A) and within each lobule are number of sinusoids, which are discontinuous vessels built from specialized fenestrated endothelial cells of the liver. Stellate cells are located in the space of Disse between the hepatocyte cords and sinusoids. Kupffer cells, which are the specialized macrophages of the liver, also reside in sinusoids. Hepatocytes secrete bile salt into the bile canaliculi that lead to the bile duct. Cholangiocytes are the epithelial cells lining the bile duct (Figure 2B) [11]. When someone gets malaria, liver involvement in malaria is common in patients of severe malaria and may manifest as jaundice, hepato-

megaly, and elevated liver enzymes like aspartate and alanine transaminases [12]. Malaria mechanisms involve female *Anopheles* mosquito and human host. Mosquito transfer sporozoites to liver via blood. Nevertheless, the mechanism of liver damage remain controversial. Parasite damage is not completely known [13]. Hyperbilirubinemia, mainly unconjugated, is a common feature of *P. falciparum* malaria and is attributed to hemolysis of both parasitized and non-parasitized erythrocytes and partly due to liver damage [14]. Therefore, well-informed changes in blood parameters in malaria infection and hepatic function enable the clinician to establish reliable diagnosis and therapeutic interventions.

Liver tissues of malaria patient without hyperbilirubinaemia show enlarged sinusoidal area, haemozoin pigment within the hyperplastic Kupffer cells, and inflammatory cells within the portal tract (Figure 3, D-F). In hyperbilirubinaemia group (Figure 3, G-I), liver tissues show dense inflammatory cell infiltration in the portal tract. At higher magnification, hyperplastic Kupffer cells are visible and contain haemozoin pigment. Sinusoid areas are often congested. CV contains numerous PRBCs [15].

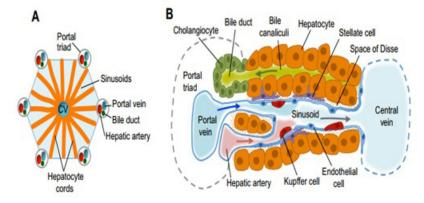

Figure 2: Normal liver structure and functions adopted from Gordillo et al., 2015

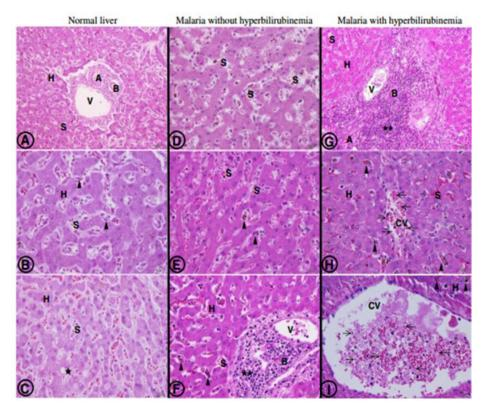

Figure 3: Histopathological changes of liver tissue from normal controls (A-C), from severe *P. falciparum* malaria patients without hyperbilirubinaemia (D-F) and from severe *P. falciparum* malaria with hyperbilirubinaemia (G-I). Images A and G are shown at 200x magnification, adopted from Viriyavejakul et al., 2014.

5. Anatomical Changes of Red Blood Cell in Severe Malaria Infection

Blood consist of Red Blood Cells (RBC), White Blood Cells (WBC), plasma, and platelets. They have three main functions: transportation, regulation and protection. RBCs are the most abundant cell type in the human body. It has more hemoglobin to be stored in human RBC. Hemoglobin is a respiratory pigment, which binds to either oxygen or carbon dioxide. This allows oxygen to be transported around our body to our tissues and organs. On one hand, WBC has an important role to against external invaders such as parasites, bacteria and other infectious diseases. They made up in the bone marrow from multiple-potent cells called hematopoietic stem cells. They also exist in all parts of the body, including connective tissue, lymph system and the blood stream. On the other hand, platelets have an essential role as clotting [16]. Normal blood cells can be seen in the (Figure 4A). Normal matures RBCs are biconcave, discshaped, and anuclear. It is approximately 7-8 microns in diameter. Once normal RBCs infected by *P. falciparum* malaria, the RBC shape and size normally changed from normal shape to abnormal shaped based on the duration of infection [17]. The changing of infected RBCs as indicated in the (Figure 4B).

P. falciparum development on infected RBCs based on the malaria parasite stages and as well as time consuming. The infection may cause RBC unable do the function properly. *P. falciparum* stages are consisting of Early Ring (ER) stage, Late Ring (LR) stage, Early Tropzoite (ET) stage, Late Trophozoite (LT) stage, Early Schizont (ES), Late Schizont (LS), female gametocyte, and male gametocyte. The parasite stages develop itself from ER to gametocyte based on the hours. Mostly, infected RBC (iRBC) forms and sizes totally distinct from

normal RBC because of malaria parasites multiply in the RBC. In trophozoites stages, iRBC a little bit enlarges if compared with normal RBC due to parasites progress to be schizonts which contain thousands *merozoites*. Schizont stages, iRBC absolutely increased to develop merosomes become mature to release. *Gametocytes* stage development, early-stage *gametocytes* are sequestered (from stage 1-3; however, in stage 4 start change the shape to be mature), and only mature stage V gametocytes can be formed as banana shape.

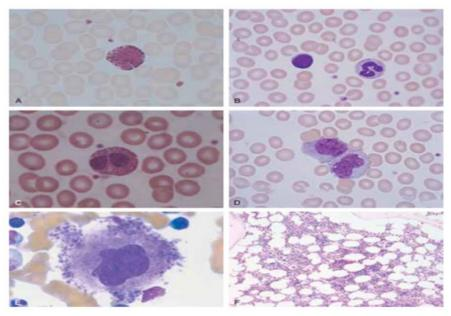

Figure 4A: (A) Red blood cells, platelets, and a basophil. (B) Lymphocyte (left) and neutrophil (right). (C) Eosinophil. (D) Monocytes. (E) Megakaryocyte with platelets. (A–E 600) (F) Normal bone marrow (200). (From Valerie: Essential of anatomy and physiology, ed. 5. F.A. Davis, 2007, p. 256.)

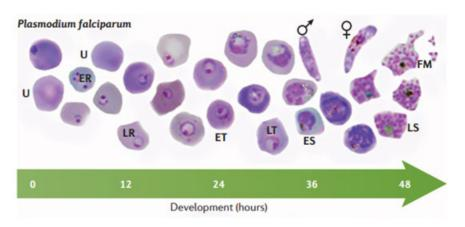

Figure 4B: Uninfected RBC (U), early ring stage (ER), late ring stage (LR), early trophozoite stage (ET), late trophozoite stage (LT), early schizont (ES), late schizont (LS), and a type of form merozoite (FM) that can be seen in the above figure.

6. Discussion

Cytoadherence is the ability of parasites to adhere to the vascular endothelium. Mature forms of parasites (asexual stage and *gametocytes*) can adhere to the vascular endothelium of several organs (lung, heart, brain, lung, liver, and kidney), the subcutaneous adipose tissues and the placenta [13]. The development of malaria parasite within certain period may cause severe malaria. Sever infestation of RBC by *P. falciparum* and resultant hemolysis results in rising bilirubin. Sequestration of the parasite-infected RBC in the capillaries causes clogging of the capillaries in the important organs and the resultant

ischemia can lead to organ system dysfunction [8]. Therefore, left treated malaria parasites; it may lead to the pathogenesis of malaria such as severe malaria anemia and cerebral malaria.

7. Concluding Remarks

In summary, this study highlighted the findings of this review showed that *P. falciparum* malaria infection is causing liver damage and RBC destruction. As a result, liver tissue from malaria patients showed that enlarged sinusoidal area and infected RBC indicated inflamed to change the sizes and shapes RBC in various stages such as early infected stages, late infected stages, schizont, and *gametocytes* stages.

8. Acknowledgement

The authors thank the National Health Laboratory, Ministry of Health Timor-Leste, College of Medicine and Public Health, Ubon Ratchathani University, Center for Excellence in Biomedical Sciences and Engineering, Ubon Ratchathani University, Thailand, and also Institute for Medical Research, Malaysia.

References

- Gebreyohannes EA, Bhagavathula AS, Seid MA, Tegegn HG. Anti-malarial treatment outcomes in Ethiopia: a systematic review and meta-analysis. Malaria journal. 2017; 16(1): 269.
- World Health Organization. World Malaria Report 2016. World Health Organization 2017
- Sriwichai P, Karl S, Samung Y, Kiattibutr K, Sirichaisinthop J, Mueller I, et al. Imported Plasmodium falciparum and locally transmitted Plasmodium vivax: cross-border malaria transmission scenario in northwestern Thailand. Malaria journal. 2017; 16(1): 258.
- Baheti R, Laddha P, Gehlot R. Liver involvement in falciparum malaria–A Histo-pathological analysis. J Indian Acad Clin Med. 2003; 4(1): 34-8.
- Pasternak ND, Dzikowski R. PfEMP1: an antigen that plays a key role in the pathogenicity and immune evasion of the malaria parasite Plasmodium falciparum. The international journal of biochemistry & cell biology. 2009; 41(7): 1463-6.
- Van den Steen PE, Deroost K, Deckers J, Van Herck E, Struyf S, Opdenakker G. Pathogenesis of malaria-associated acute respiratory distress syndrome. Trends in parasitology. 2013; 29(7): 346-58.
- Lima-Junior JdC, Pratt-Riccio LR. Major histocompatibility complex and malaria: focus on Plasmodium vivax infection. Frontiers in immunology. 2016; 7: 13.
- Viriyavejakul P, Khachonsaksumet V, Punsawad C. Liver changes in severe Plasmodium falciparum malaria: histopathology, apoptosis and nuclear factor kappa B expression. Malaria journal. 2014; 13(1): 106.
- Judice CC, Bourgard C, Kayano AC, Albrecht L, Costa F. MicroRNAs in the host apicomplexan parasites interactions: a review of immunopathological aspects. Frontiers in cellular and infection microbiology. 2016; 6: 5.
- 10. Rangel G. Clinical biomarker in malaria infection: A systematic review on microRNA; 2018.

- Gordillo M, Evans T, Gouon-Evans V. Orchestrating liver development. Development. 2015; 142(12): 2094-108.
- Al-Salahy M, Shnawa B, Abed G, Mandour A, Al-Ezzi A. Parasitaemia and Its Relation to Hematological Parameters and Liver Function among Patients Malaria in Abs, Hajjah, Northwest Yemen. Interdisciplinary perspectives on infectious diseases. 2016; 2016: 5954394.
- Autino B, Corbett Y, Castelli F, Taramelli D. Pathogenesis of malaria in tissues and blood. Mediterranean journal of hematology and infectious diseases. 2012; 4 (1): e2012061.
- Riganti M, Pungpak S, Sachakul V, Bunnag D, Harinasuta T. Opisthorchis viverrini eggs and adult flukes as nidus and composition of gallstones. The Southeast Asian journal of tropical medicine and public health. 1988; 19(4): 633-6.
- Scanlon VC, Sanders T. Essentials of anatomy and physiology: FA Davis; 2014.
- Phillips MJ, Delsuc F, Penny D. Genome-scale phylogeny and the detection of systematic biases. Molecular biology and evolution. 2004; 21(7): 1455-8.
- Sharma M, Nand N, Kumar H, Suman L. Evaluation of liver functions in falciparum malaria. JIMSA. 2012; 25: 229-30.